

# CASO 1

**Remoção pino de fibra de vidro  
Dente 27 Raízes MV, DV e P**



# ENDODONTIA GUIADA

remoção pinos de fibra de vidro  
nos canais: Mv, Dv e P

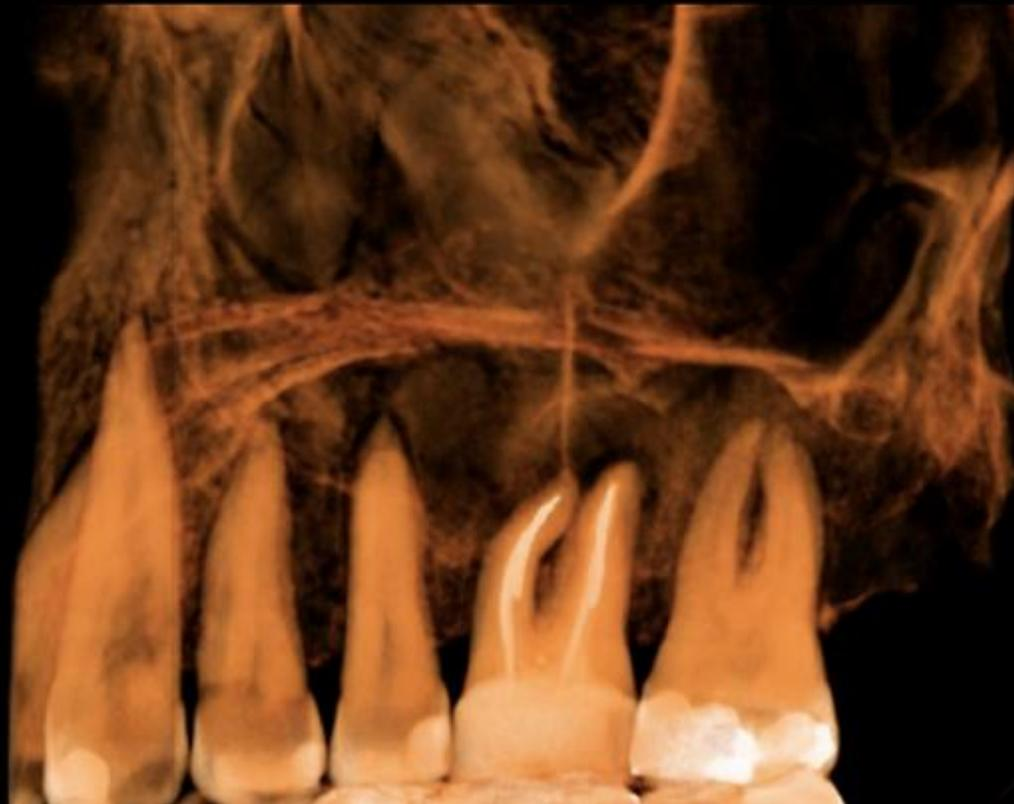

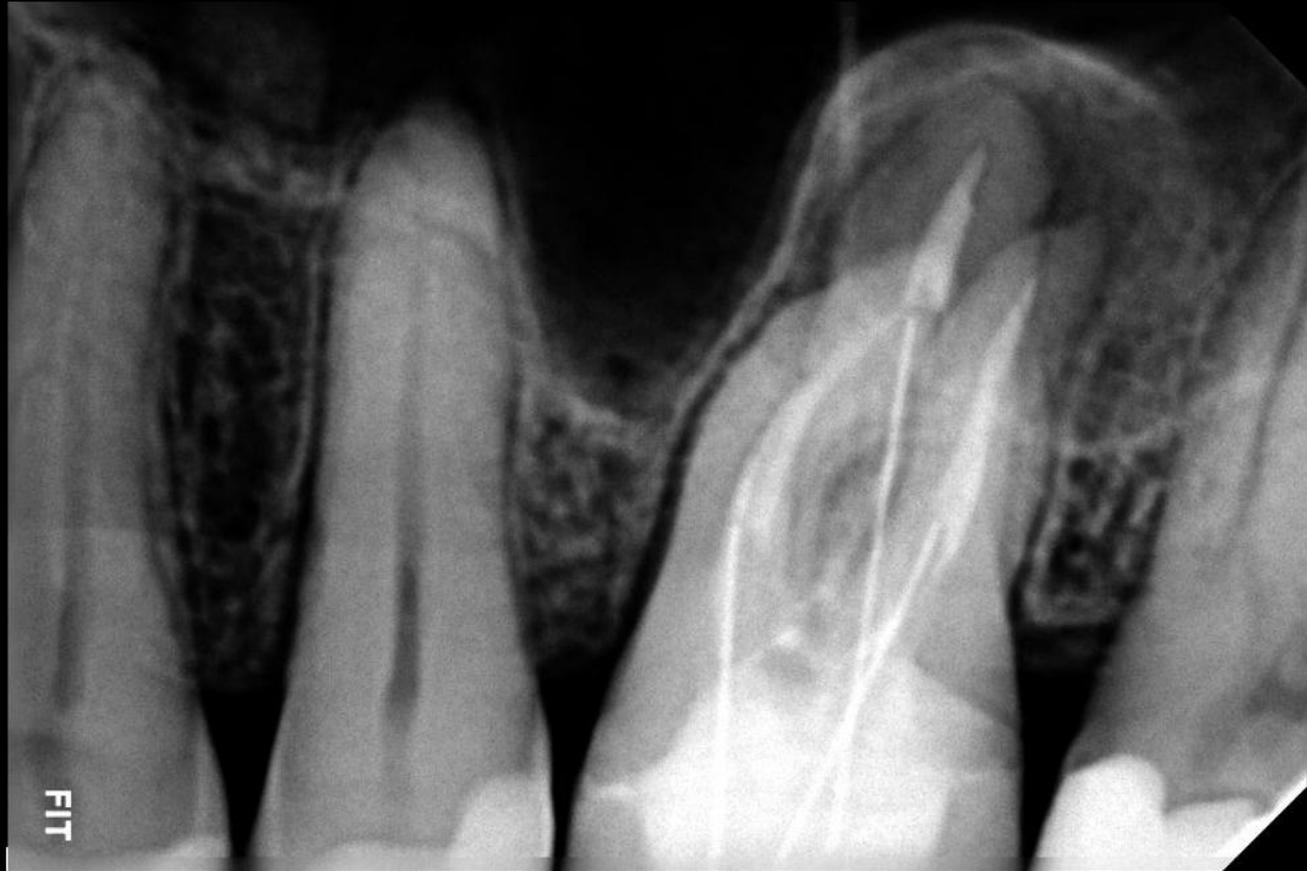

# RADIOGRAFIA INICIAL

# RECONSTRUÇÕES EM 3D

RECONSTRUÇÃO CORONAL



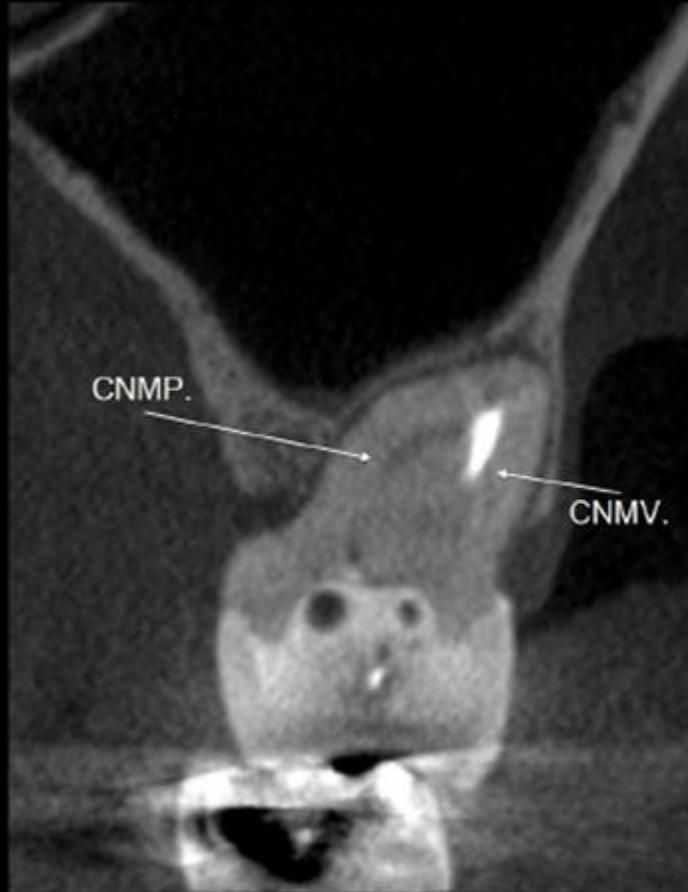

RECONSTRUÇÃO CORONAL

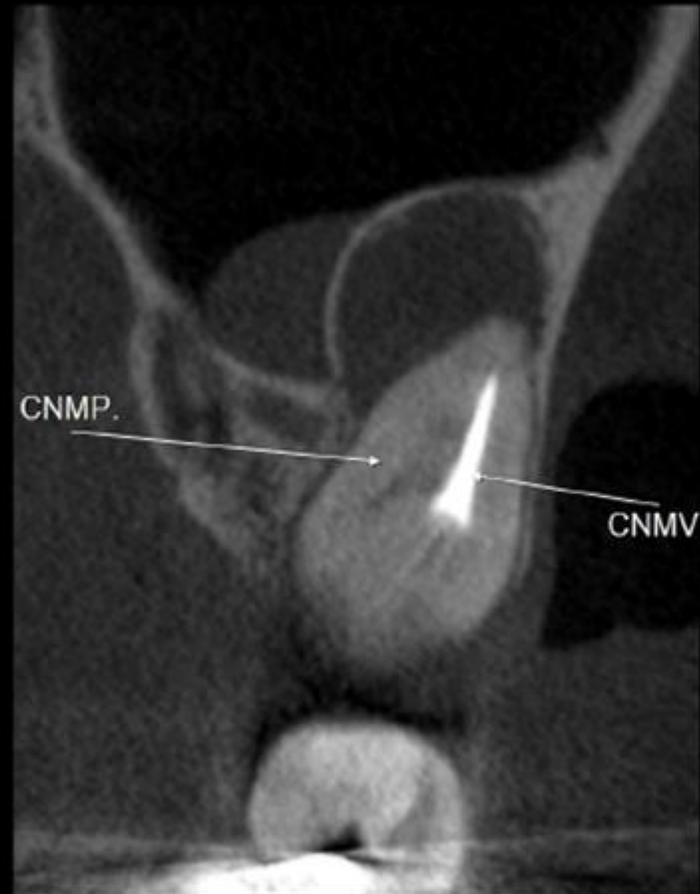

RECONSTRUÇÃO CORONAL



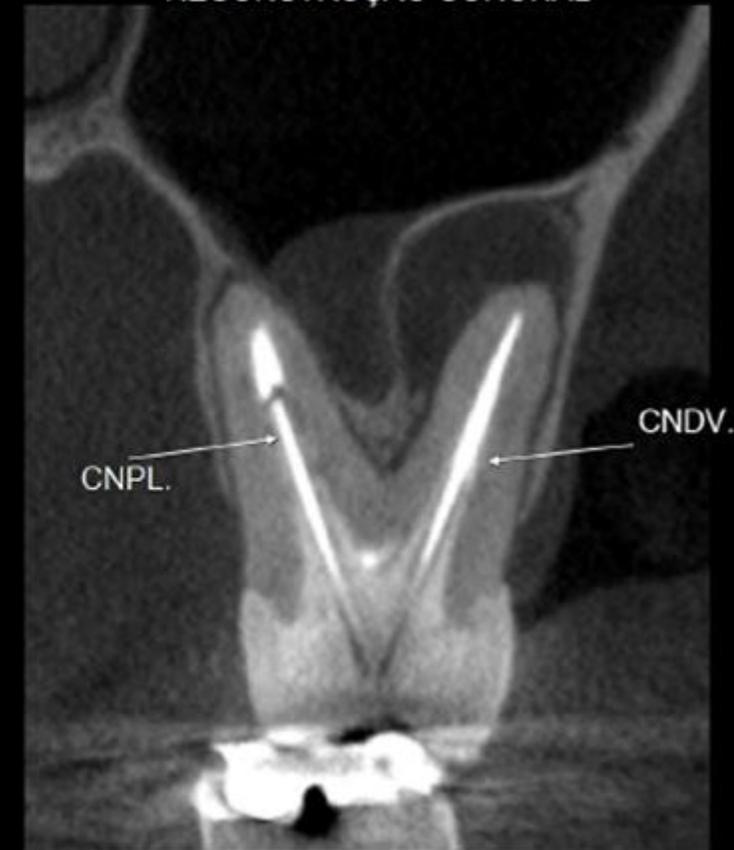

# RECONSTRUÇÕES EM 3D

RECONSTRUÇÃO SAGITAL

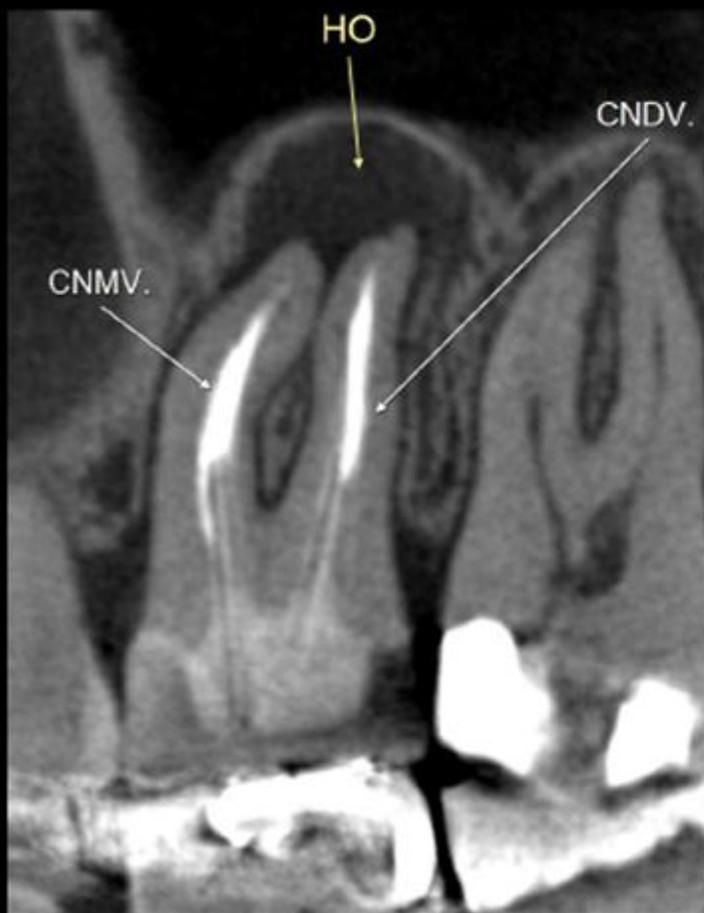

RECONSTRUÇÃO SAGITAL



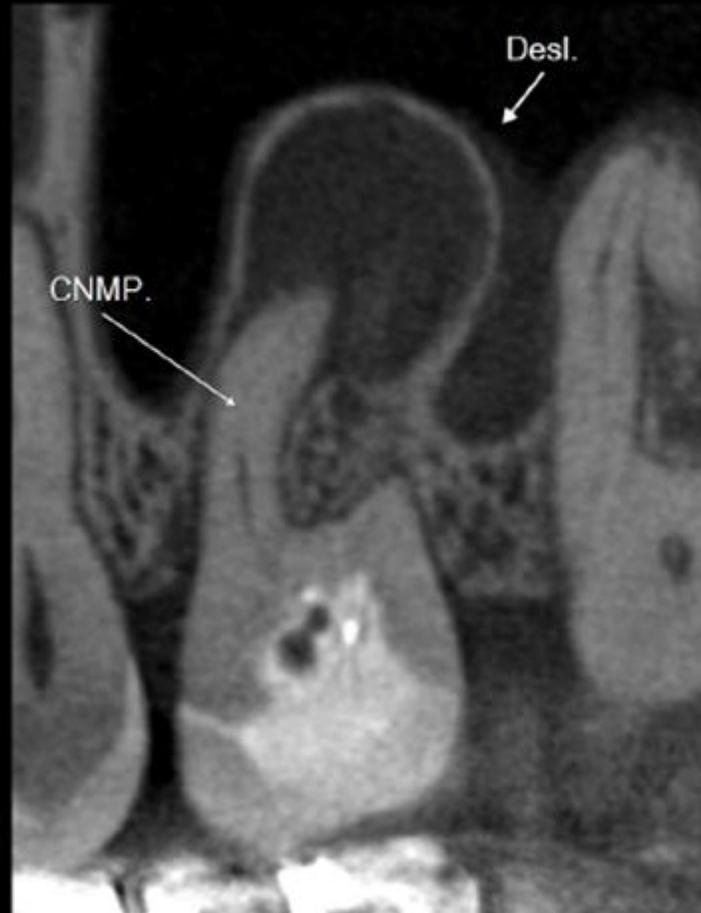

RECONSTRUÇÃO SAGITAL





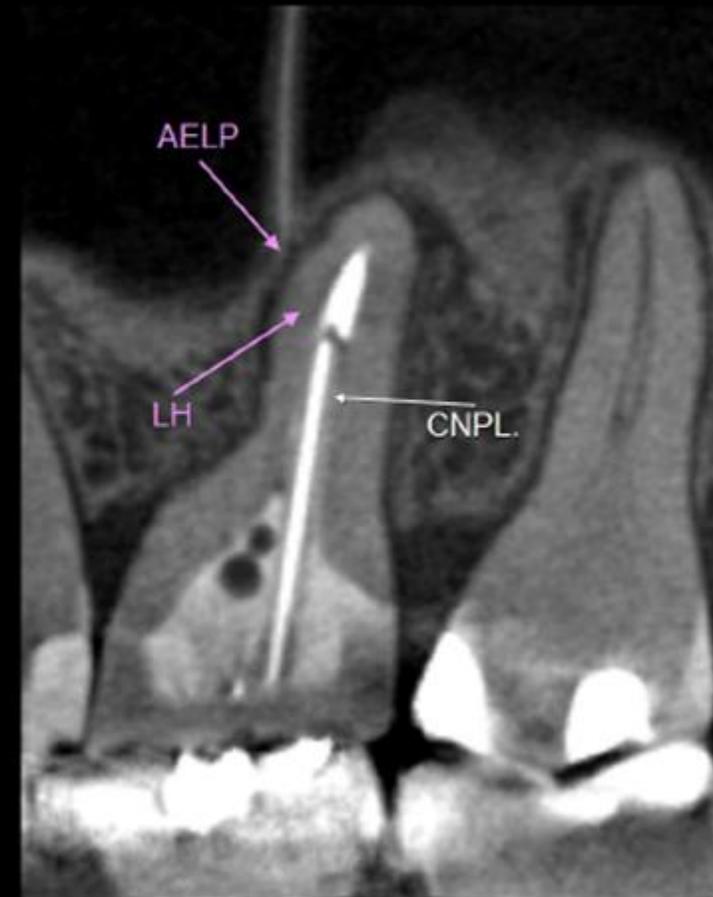

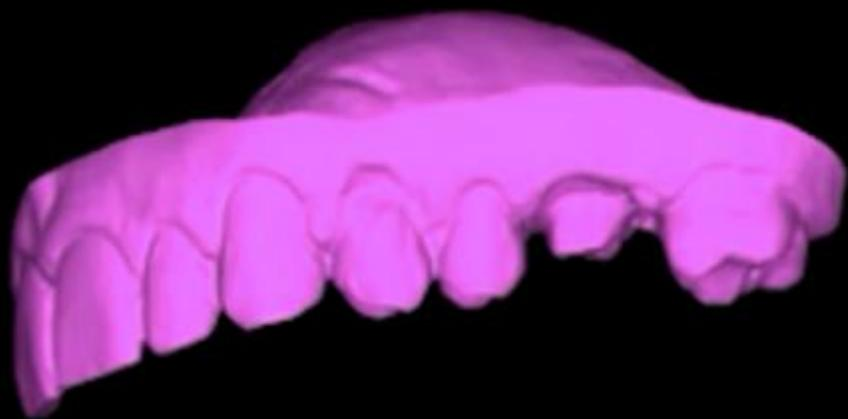

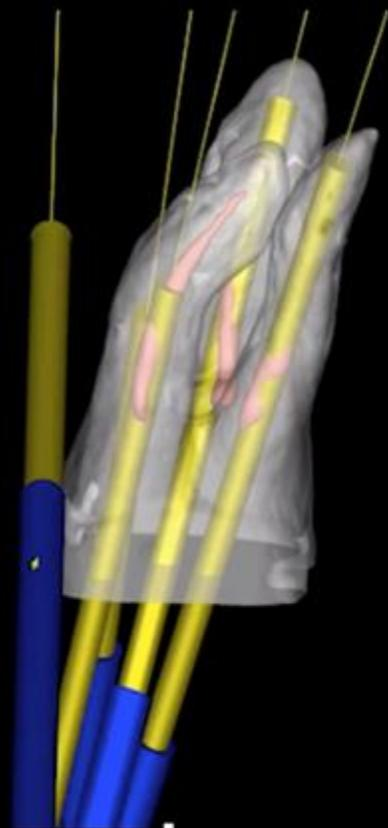

**ESCANEAMENTO + PLANEJAMENTO + CONFECÇÃO DA GUIA**





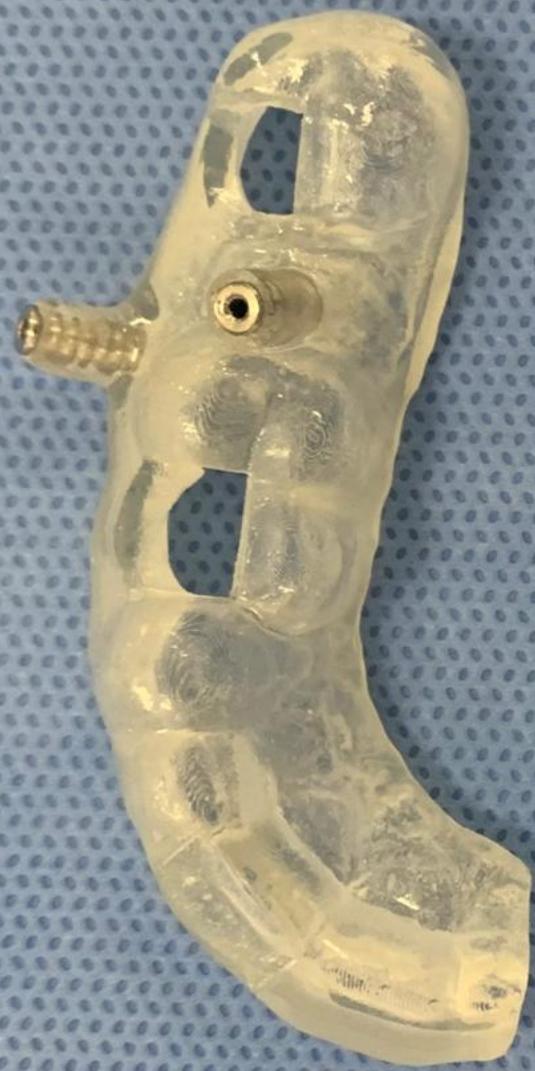

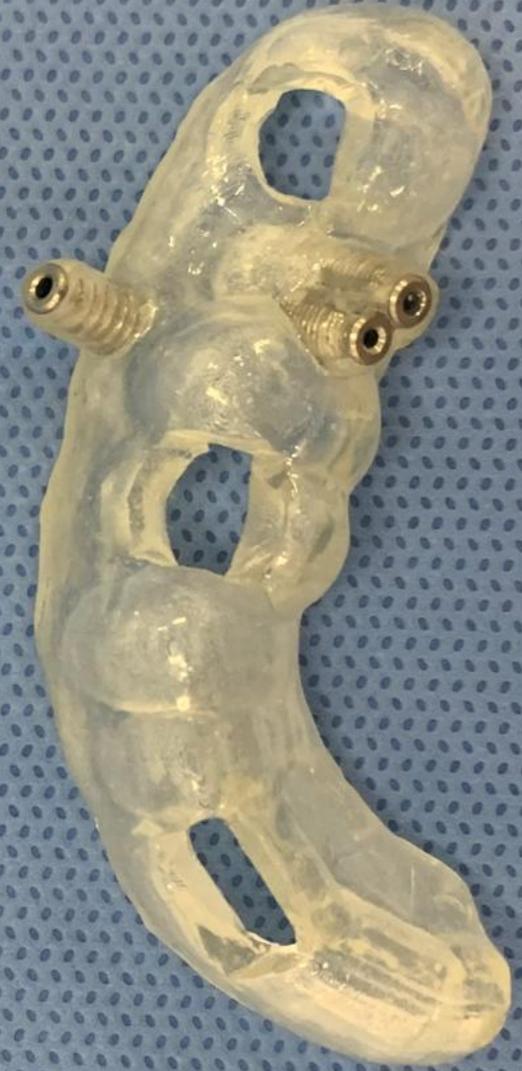

# ADAPTAÇÃO DAS GUIAS



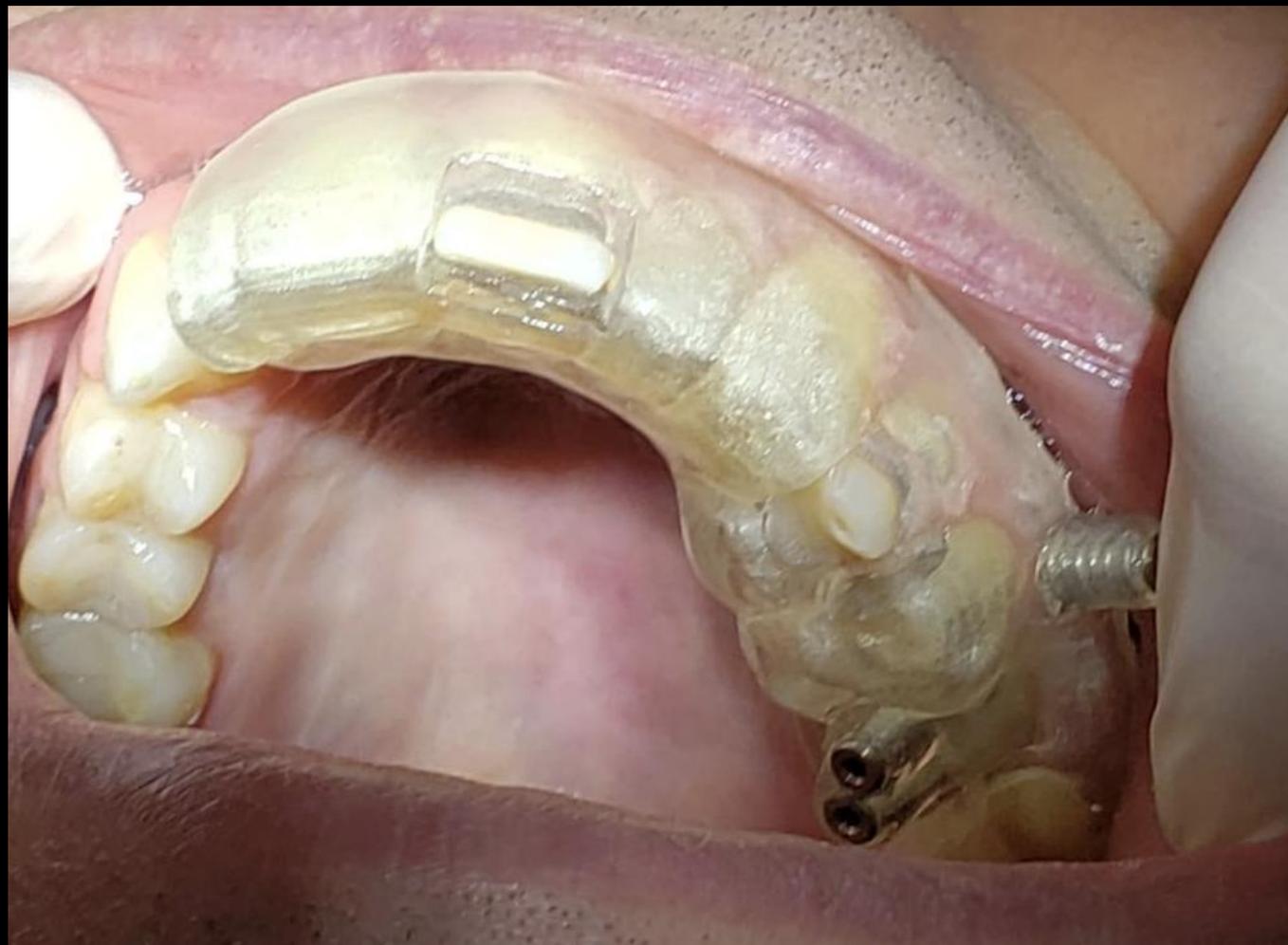

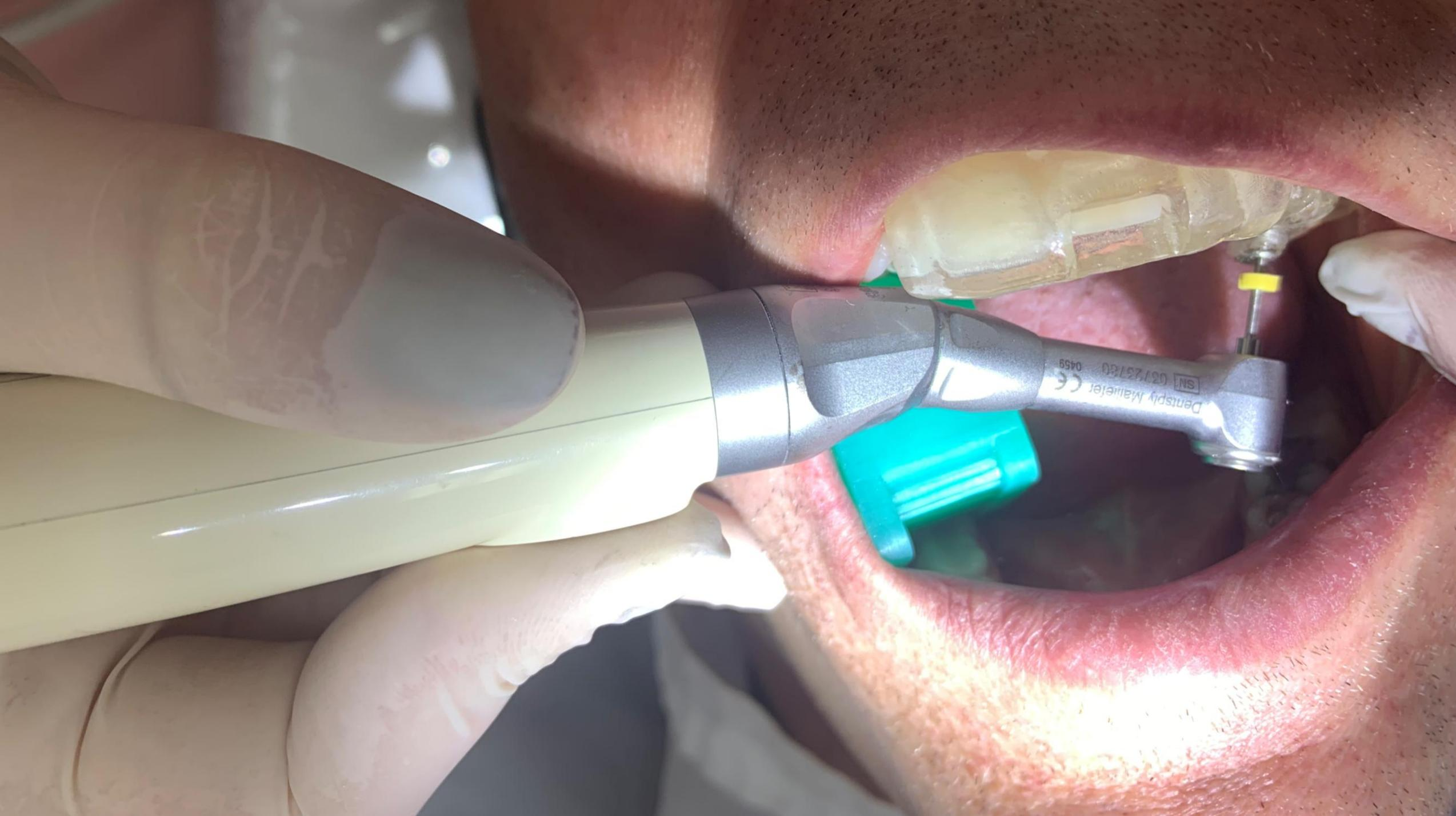

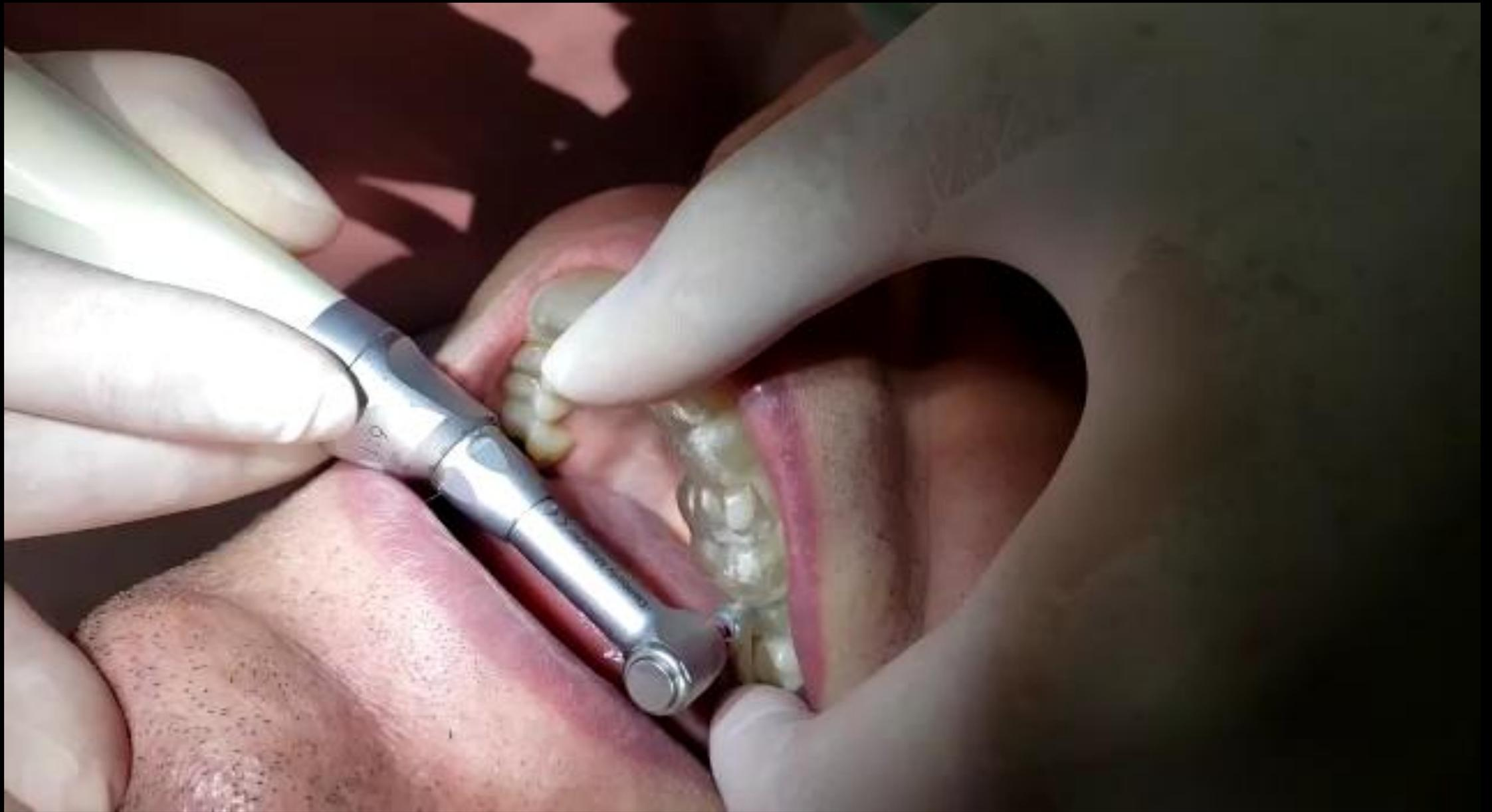

# REMOÇÃO DO PINO PALATINO



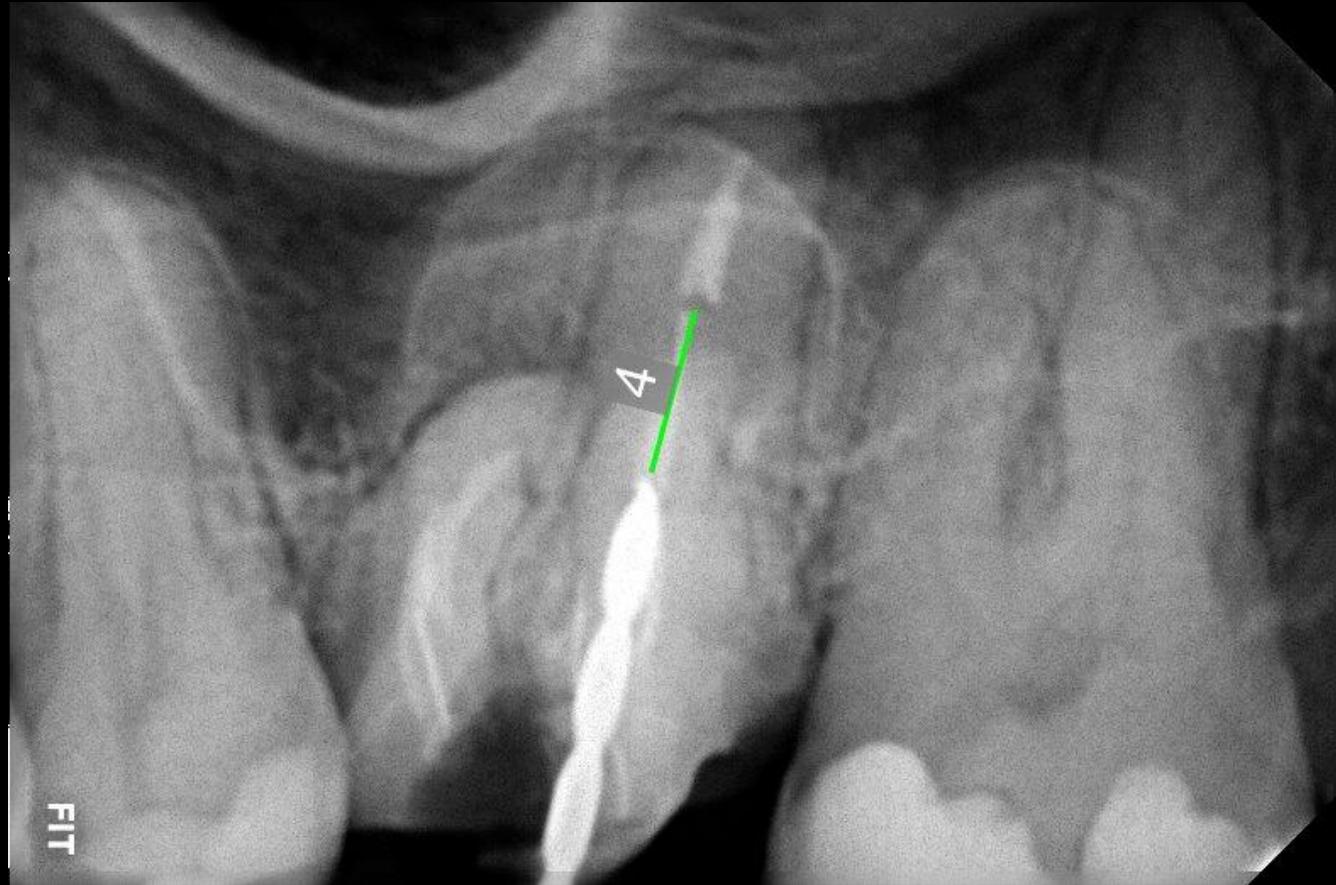

# REMOÇÃO DO PINO PALATINO



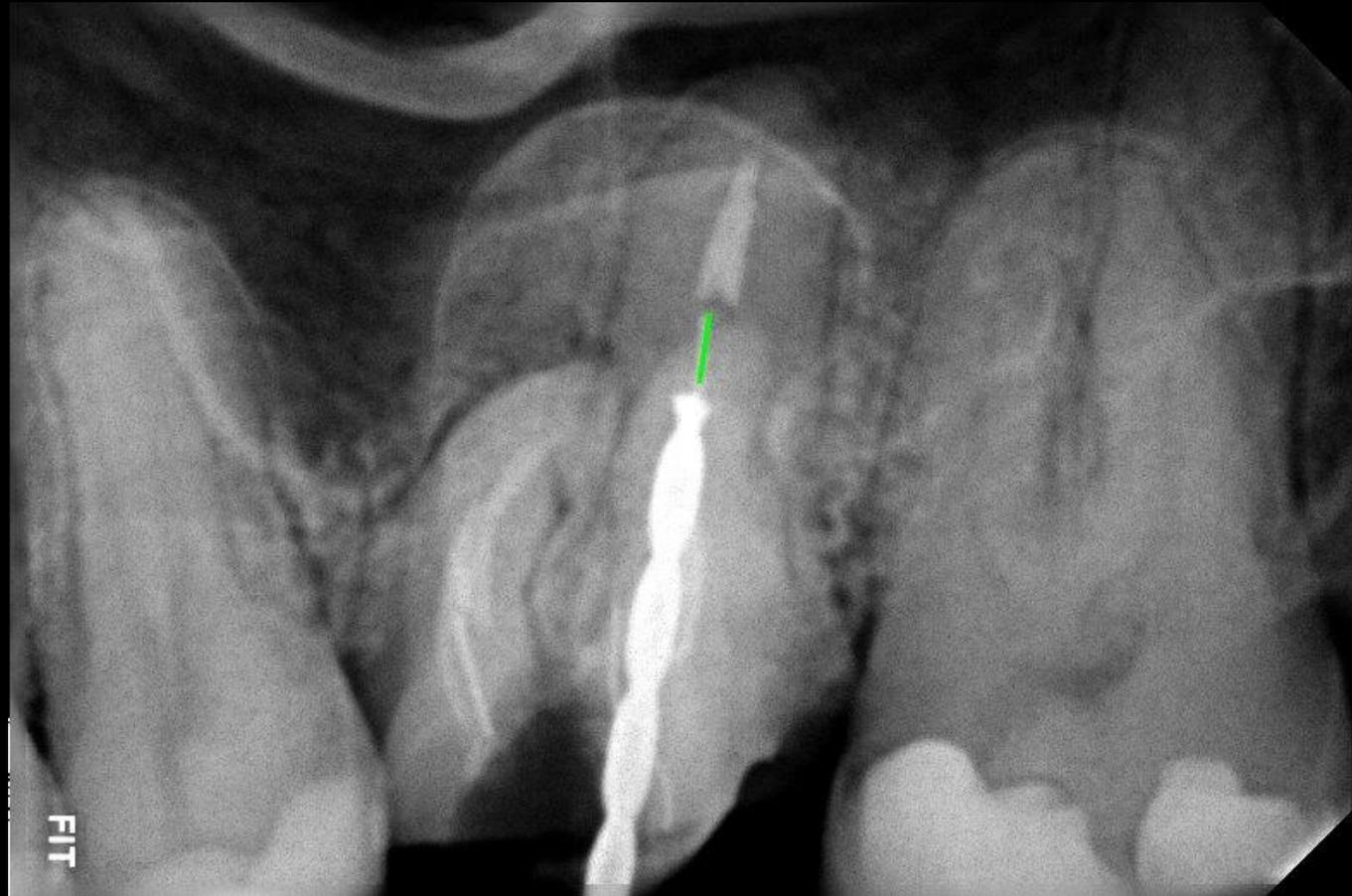

# REMOÇÃO DO PINO PALATINO



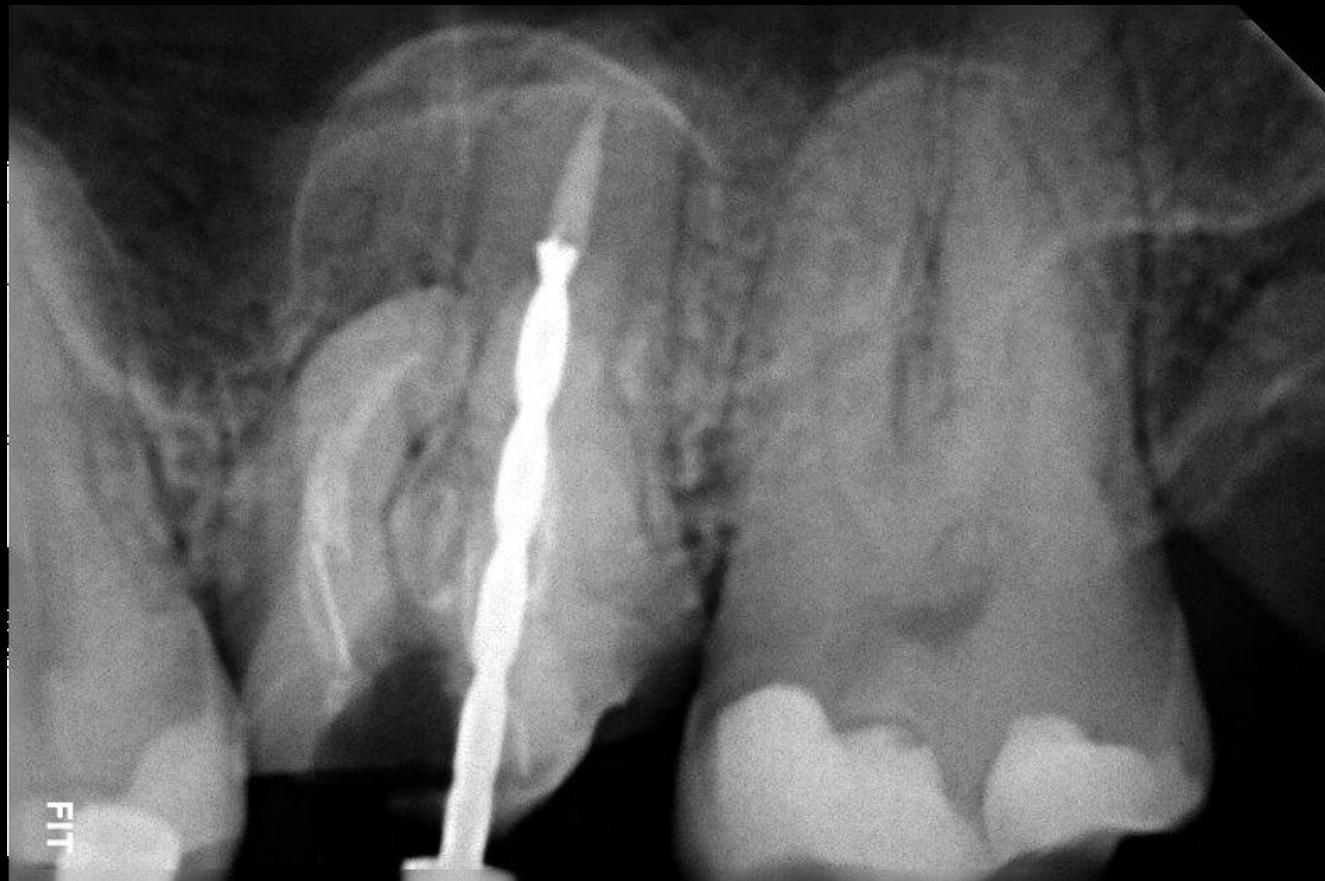

# REMOÇÃO DO PINO MÉSIDO-VESTIBULAR



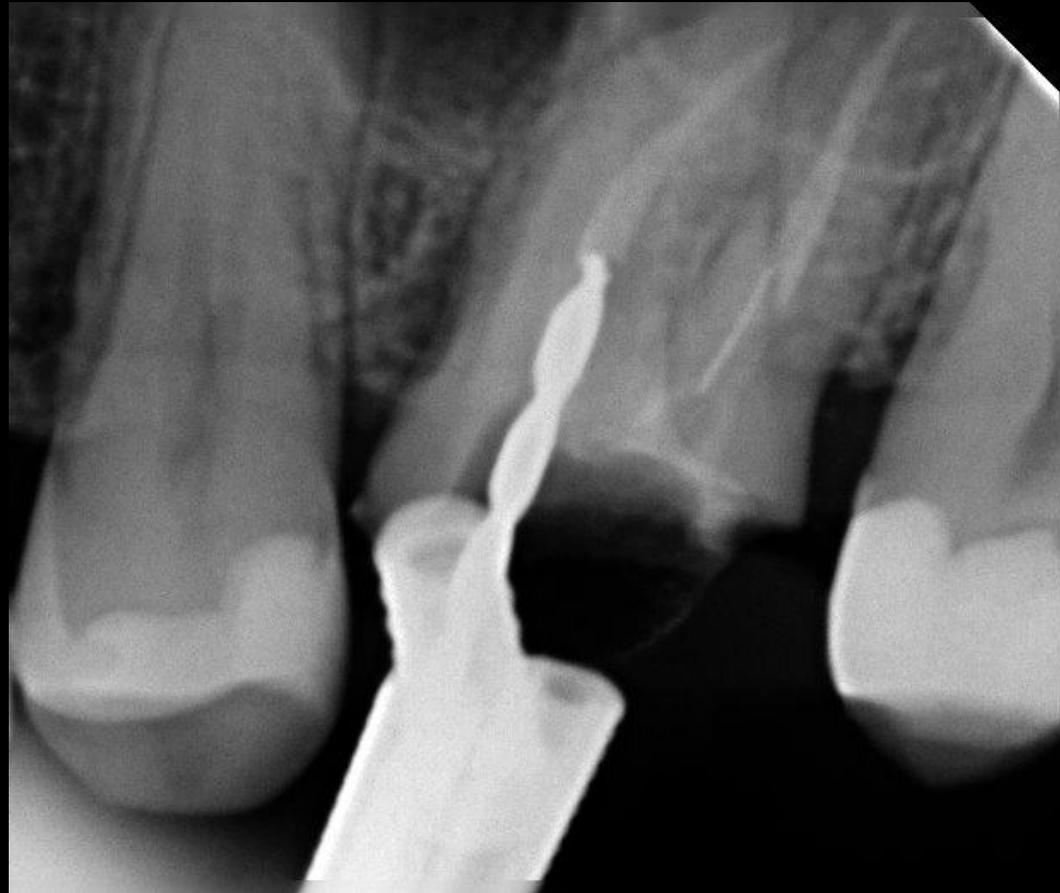

# REMOÇÃO DO PINO DISTO-VESTIBULAR



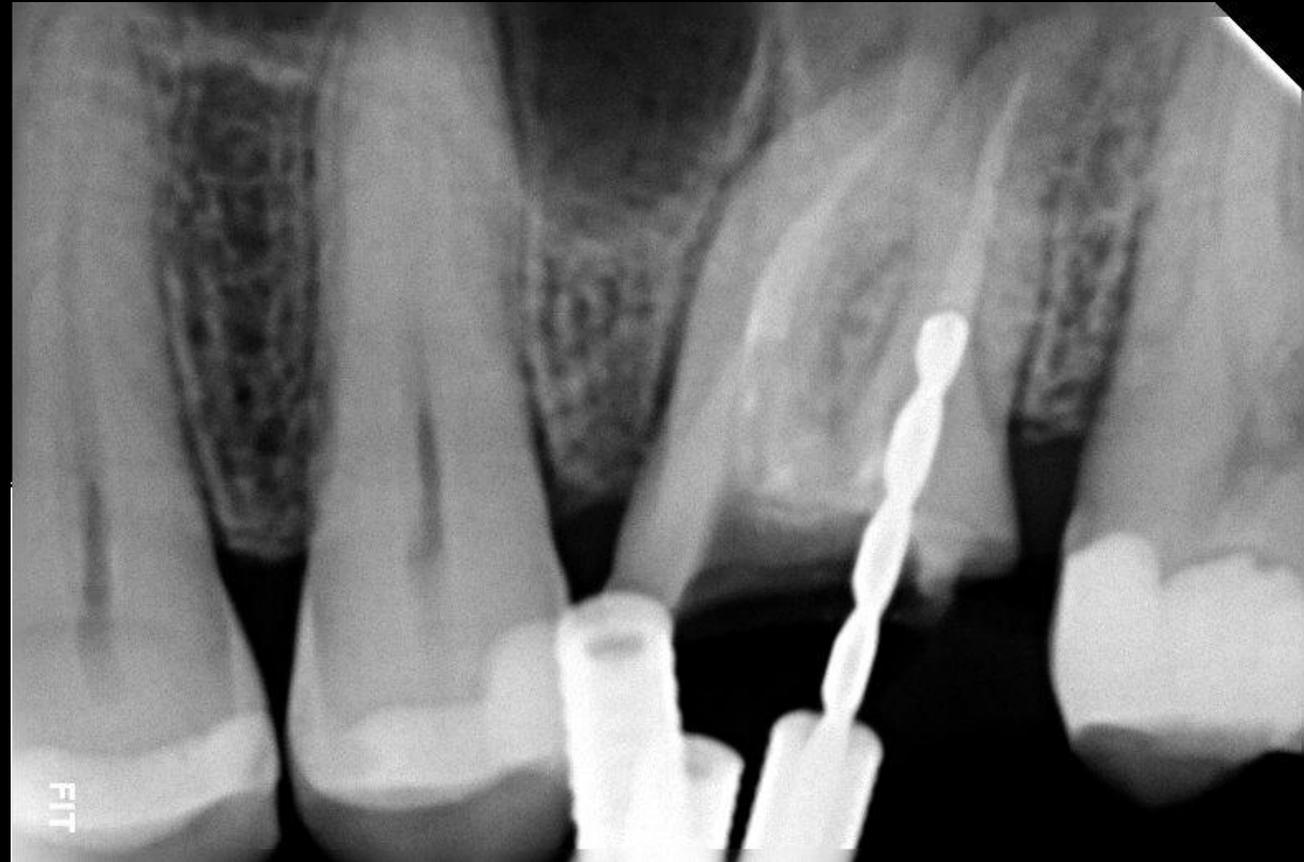

# REMOÇÃO DOS PINOS E DA OBTURAÇÃO



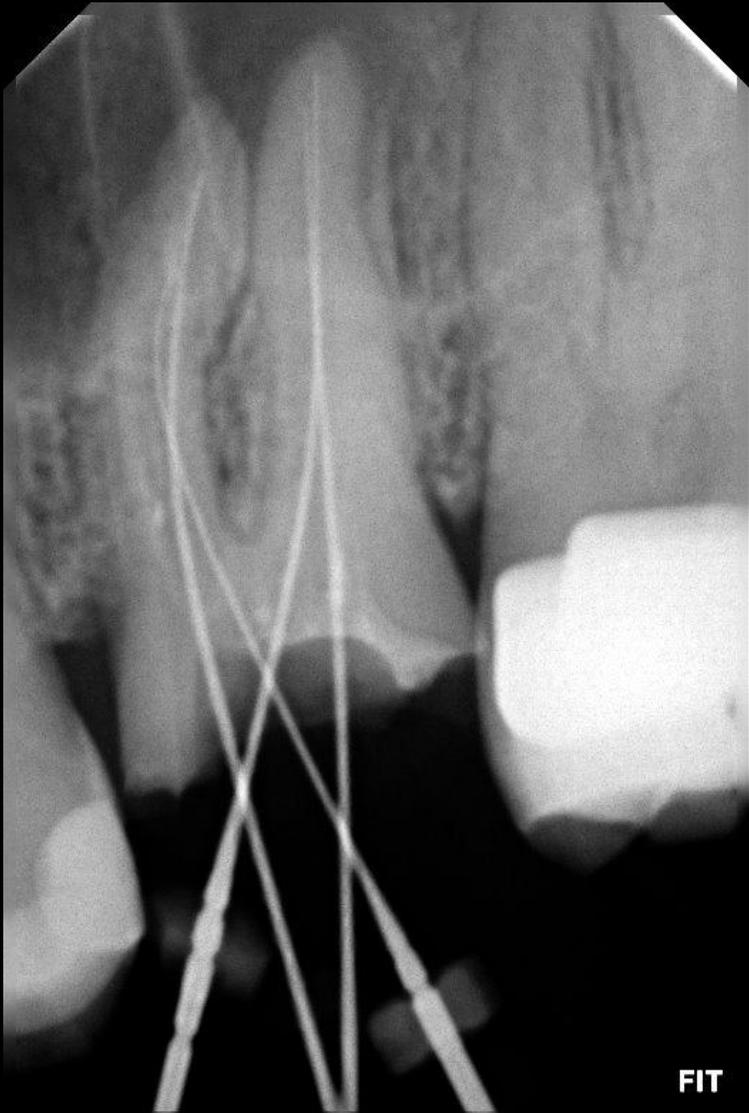

CANAL MV2 LOCALIZADO COM  
AUXÍLIO DE MICROSCOPIA

